CASE REPORT

IJPHY

Acute Motor Axonal Neuropathy: A Challenging Rehabilitation Case of a 6-Year-Old Child with Respiratory Failure

¹Rajeev Kumar Singh ^{*2}Prince Rohilla ³Shazia Mattu ⁴Harish Sharma ⁵Samarpita Senapati ⁶Deepak Kumar

ABSTRACT

Background: Acute motor axonal neuropathy (AMAN) is an autoimmune disorder that targets the axons of motor neurons without significant demyelination or sensory involvement. It primarily affects the lower motor neurons, leading to muscle weakness and diminished reflexes. It is a subtype of Guillain-Barre syndrome. Acute Motor Axonal Neuropathy (AMAN) in children shares similarities with adult presentations but also shows unique characteristics due to developmental and physiological differences. It typically appears after the third year of life.

Case Summary: A 6-year-old male child was reported to the emergency room with ascending weakness, drooling of saliva, and difficulty in breathing, along with flaccid tetraplegia and areflexia. An electrophysiological examination showed severe motor axonal neuropathy.

Interventions: A progressive program is designed using functional exercises.

These are as follows: Functional Training, Cardio-respiratory Training, Balance Training, and Coordination Training. Exercises progressed from passive ROM through gravity-eliminated AROM and antigravity-AROM to resisted functional exercises.

Outcome measures: The outcome measures are, Muscle Strength using Manual Muscle Testing (MMT); Disability and Progression of the disease using the Overall Neuropathy Limitation Scale (ONLS) and Hughes Severity Scale; Cardio-respiratory fitness using Borg Rating of Perceived Exertion (Original); (BBS); Mobility using Dynamic Gait Index (DGI).

Conclusion: Hence, structured and supervised exercises, including supervised cycling or prescribed unsupervised exercises and aerobic activities, have significantly improved strength, balance, gait, and cardiorespiratory functions.

Keywords: Guillain-Barre Syndrome; Child; AMAN; Respiratory Insufficiency, Functional Capacities, Muscle strength.

Received 11th December 2024, accepted 04th March 2025, published 09th March 2025



www.ijphy.com

 ¹Assistant Professor and Neuro-Physiotherapist, School of Physiotherapy and Rehabilitation Sciences, K.R. Mangalam University, Gurugram, Haryana, India.
 ³Physiotherapist, School of Physiotherapy and Rehabilitation Sciences, K.R. Mangalam University, Gurugram, Haryana, India.
 ⁴Associate Professor, Department of Physiotherapy, Teerthanker Mahaveer University, Moradabad, Uttar Pradesh, India.
 ⁵Assistant Professor, Department of Physiotherapy, Teerthanker Mahaveer University, Moradabad, Uttar Pradesh, India.
 ⁶Assistant Professor, School of Physiotherapy and Rehabilitation Sciences, K.R. Mangalam University, Gurugram, Haryana, India. 10.15621/ijphy/2025/v12i1/1678

CORRESPONDING AUTHOR

*2Prince Rohilla

Physiotherapist, VMMC and Safdarjung Hospital, New Delhi, India. E-mail: princephysio98@outlook.com

This article is licensed under a Creative Commons Attribution-Non Commercial 4.0 International License. Copyright © 2025 Author(s) retain the copyright of this article.

(ce)) ar-no

INTRODUCTION

Acute motor axonal neuropathy (AMAN) is a subtype of GBS characterized by decreased compound muscle action potentials (CMAP). It is an autoimmune disorder, ascending polyneuropathy, which manifests itself as a lower motor neuron lesion. It occurs mainly after a prior infection [1]. GBS has a rare worldwide prevalence of 1.2-2.3 per 100,000 persons per year [2]. AMAN is rarely reported in Western countries (3-5% of all reported GBS cases) and has the most severe respiratory symptoms of all GBS variants [3,5]. However, a higher frequency of AMAN is reported in Japan, Pakistan, India, China, and Mexico, ranging from 28% to 67% [2]. Typically, it begins with distal, symmetrical paraesthesia, followed by increasing limb weakening. A common symptom is pain, which is generally reported as a deep ache or cramp in the buttocks, thighs, or between the shoulders. Most patients eventually recover completely or nearly completely, with the ability to walk alone after 3 months and with only minor remaining complaints by the end of the first year [3,4]. A case of a 6-year-old male with significant respiratory compromise caused by AMAN was treated with IVIG. The Patient was on positive pressure ventilatory support and under neurorehabilitation training.



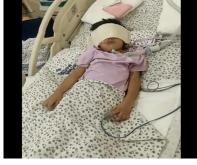

Picture 1: Child on SIMV support

Patient information: On 25 September 2021, a 6-year-old male patient presented to the Emergency Department of Rainbow Children's Hospitals, Malviya Nagar, New Delhi, with ascending weakness, drooling saliva, and difficulty breathing. He had no significant past medical history. He is a student and enjoys running and playing with his elder sister. He had no history of traveling or infection.

Physical Examination: Dysphonia, flaccid tetraplegia, and areflexia were found in the neurological examination.



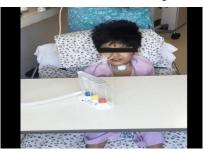

Picture 2: Child after some weeks of hospital stay, improving with respiratory status

Diagnosis and Assessment: In electrophysiological studies, motor conduction blocks in all peripheral nerves suggest severe motor axonal neuropathy. The child started with IVIG. While re-examining the patient, it was found that the child was tachypneic and not maintaining saturation on room air; his Gag was also absent. The power in his limb was 1/5. As seen in Picture 1, the child was on ventilatory support for 28 days and gradually weaned off to BIPAP from the ventilator with oxygen support after some time. After some days, respiratory exercise and pulmonary conditioning were merged with the protocol, as depicted in Picture 2. Physiotherapy was started after the stabilization of vitals. The child's initial assessment at the first session was done by reviewing various systems, as shown in Table 1.

System Review	Result
Cardiopulmonary	Intact: RHR 90 beats per minute; BP 100/80 mm of Hg; Respiratory rate 20 breaths per minute
Musculoskeletal	Impaired: forward head posture, weakness in all extremities
Neuromuscular	Impaired: slow, uncoordinated gross movement, poor balance, decreased lo- comotion.
Communication, cogni- tion, and Learning style	Intact: Able to understand and communi- cate in English and Hindi very well. Cog- nitively sound, visual, and verbal learner.



Motor NCS Inver / Sites Muscle Latency Amp. Duration Segments Distance Velocity Windian - APB - 3.33 Winter - APB 1.00 4.40 Windian - APB 2.97 0.93 3.39 Ethow Winter - APB 4.40 Windian - APB 2.90 3.93 2.95 How Winter - APB 4.60 Windian - APB 2.90 3.93 2.05 Winter - APB 1.90 4.40 Windian - APB 2.90 3.04 Ethow Winter - APB 1.90 4.40 Windian - APB 2.90 3.04 4.40 Ethow Winter - APB 1.90 7.70 Windian - ADM NR Winst - ADM NR B.Ethow Winst - ADM NR Percenal - EOB NR Antile - EOB NR F.70 Antile - EOB NR Antile EOD NR F.70 Antile - EOB NR Winter - APA Winter - APA Peroneal -	Nerve / Sites Muscle Latency Amp. Duration Segments Distance Velocity L Median - APB APB 0.9 3.33 Wrist - APB m/s m/s Elsow APB 2.57 0.9 3.33 Wrist - APB 6.41 Elsow APB 0.41 0.7 3.38 Elsow Wrist 6.64 R Main - APB 2.50 3.9 3.05 Wrist - APB 5.47 L Uinar - ADM APB 5.47 3.0 4.48 Elsow - Wrist 170 57 L Uinar - ADM NR Bellow - Wrist ADM NR NR 7 B Elsow ADM NR Bellow - Wrist NR 8 8 NR B Elsow ADM NR Bellow - Wrist ADM NR NR B Elsow ADM R Bellow NR NR NR Fib head EDB NR Ankie ANke NR				e _¥	1411	ID-00009211			10/18/2021 15:
Image ms ms/ ms mm mm <th< th=""><th>L Median - APB ms my ms mm mite Wrist APB 2.97 0.9 3.33 Wrist - APB - Elow APB 6.41 0.7 3.38 Elow Wrist - APB R Median - APB 5.47 3.0 3.05 Wrist - APB - L Unar - ADM SAT 3.0 4.48 Elow NR Virist ADM NR Wrist - ADM NR NR B Elow ADM NR B Elow NR NR B Elow ADM NR Wrist - ADM NR B Elow ADM NR B Elow NR B Elow ADM NR Portest - EDB NR Fib head EDB NR Ankle - EDB NR Arkle EDB NR Fib head - Ankle NR Arkle EDB NR Fib head - Ankle EDB NR Arkle</th><th>Motor NC</th><th><u>s</u></th><th></th><th></th><th></th><th></th><th></th><th></th><th></th></th<>	L Median - APB ms my ms mm mite Wrist APB 2.97 0.9 3.33 Wrist - APB - Elow APB 6.41 0.7 3.38 Elow Wrist - APB R Median - APB 5.47 3.0 3.05 Wrist - APB - L Unar - ADM SAT 3.0 4.48 Elow NR Virist ADM NR Wrist - ADM NR NR B Elow ADM NR B Elow NR NR B Elow ADM NR Wrist - ADM NR B Elow ADM NR B Elow NR B Elow ADM NR Portest - EDB NR Fib head EDB NR Ankle - EDB NR Arkle EDB NR Fib head - Ankle NR Arkle EDB NR Fib head - Ankle EDB NR Arkle	Motor NC	<u>s</u>							
L Median - APB 207 0.9 3.33 Wrist - APB 150 - Wrist - APB 6.41 0.7 3.39 Ethow - Wrist 150 44 FR edian - APB 6.41 0.7 3.39 Ethow - Wrist 150 44 FR edian - APB 5.47 3.0 4.48 Ethow - Wrist 170 57 L Unar - ADM APB 5.47 3.0 4.48 Ethow - Wrist 170 57 L Unar - ADM ADM NR Wrist - ADM 0 B Ethow - Wrist 170 57 L Unar - ADM ADM 0 B Ethow - Wrist 170 57 L Unar - ADM 0 B Ethow - Wrist 1 APB 16.5 A A A A A A A A A A A A A A A A A A A	L Modian - APB Wrist APB 2.57 0.9 3.33 Wrist - APB Ellow APB 6.41 0.7 3.39 Elbow - Wrist 150 44 R Modian - APB Elbow APB 5.47 3.0 4.48 Elbow - Wrist 170 57 L Uinar - ADM NR Wrist - ADM NR B Elbow - Wrist ADM NR B Elbow - Wrist ADM NR B Elbow - Wrist - ADM NR R Percenal - EOB NR Fib head EOB NR Fib head - Ankle - EOB NR Fib head EOB NR Fib head - Ankle - EOB NR Fib head EOB NR Fib head - Ankle - EOB NR Fib head EOB NR Fib head - Ankle - EOB NR Fib head EOB NR Fib head - Ankle - EOB NR Fib head EOB NR Fib head - Ankle - EOB NR Fib head EOB NR Fib head - Ankle - EOB NR Fib head EOB NR Fib head - Ankle - EOB NR Fib head EOB NR Fib head - Ankle - EOB NR Fib head EOB NR Fib head - Ankle - EOB NR Fib head EOB NR Fib head - Ankle - EOB NR Fib head EOB NR Fib head - Ankle - EOB NR Fib head EOB NR Fib head - Ankle - EOB NR Fib head EOB NR Fib head - Ankle - EOB NR Fib head EOB NR Fib head - Ankle - EOB NR Fib head EOB NR Fib head - Ankle - EOB NR Fib head EOB NR Fib head - Ankle - EOB NR Fib head EOB NR Fib head - Ankle - EOB NR Fib head EOB NR Fib head - EOB NR Fib head EOB NR Fib head - EOB NR Fib head - EOB - Ankle - EOB NR Fib head - EOB - Ankle - EOB NR Fib head - EOB - Ankle - EOB - Ankle - Ankle - Ankle - Ankle - EOB - Ankle - Ankl	Nerve / Sites	Muscle	Latency			Segments			
Elbow APB 6.41 0.27 3.39 Elbow Virisi 150 44 Wrist APB 2.50 3.9 3.65 Wrist APB 5.47 3.0 4.68 Elbow Virisi APB 5.47 3.0 4.68 Elbow Virisi ADM NR Fill ADM NR NR ADM NR AAMA EDB NR AAMA AAMA EDB NR AAMA AAM	Elbow APB 6.41 0.7 3.36 Ebow Virist 150 44 Winit APB 2.50 3.9 3.05 Winit APB Ebow APB 2.50 3.9 3.05 Winit APB Ebow APB 5.47 3.0 4.48 Ebow ADM Winit ADM NR Winit ADM NR Formation B Ebow ADM NR Winit ADM NR Formation B Ebow ADM NR Winit ADM NR Formation B Ebow ADM B Ebow Winit ADM NR Formation NR B Ebow ADM B Ebow Winit ADM NR Formation NR B Ebow ADM B Ebow Winit ADM NR Promoted EDB NR Ankie ADM NR Fib Insed EDB NR Ank							1000	11/8	
R Molian - APB	R Modian - APB 200 3.9 3.051 Wrist - APB Ellow APB 5.47 3.0 4.48 Ellow - Wrist - APB Ellow APB 5.47 3.0 4.48 Ellow - Wrist - APB Differed ADM NR Wrist - ADM NR Wrist ADM NR Wrist - ADM NR B Ellow ADM B Ellow - Wrist - ADM NR R Wrist - ADM NR Wrist - ADM NR R Wrist - ADM NR Wrist - ADM NR B Ellow ADM B Ellow - Wrist - ADM NR Fib head EDB NR Ankie - EDB NR Fib head EDB NR Fib head - Ankie NR Porosal - EDB NR Fib head - Ankie - EDB NR Ankie EDB NR Fib head - Ankie - EDB NR Tribit - AH 4.001 1.5 3.051 Pogo fossa - Ankie - EDB Ankie Ankie Ankie - Ankie - EDB NR Fib head - Ankie - EDB Tribit - AH AH 4.011 0.71 3.49 Pogo fossa - Ankie 250 Pogo fossa AH 9.11 0.73 3.49 Pogo fossa - An		APB	2.97	0.9	3.33		450		
Wrist APB 2.50 3.9 3.65 Wrist APB Elbow APB 5.47 3.0 4.48 Elbow Yorkit 70 Unar - AOM NR Elbow ADM NR Elbow Yorkit 70 B Elbow ADM NR Wrist - ADM NR R NR B Elbow ADM NR B Elbow Wrist NR Winst ADM NR B Elbow Wrist NR B Elbow ADM B Elbow Wrist NR B Elbow ADM B Elbow Wrist NR Fib head EOB NR Ankle EOB NR Fib head EOB NR Ankle EOB NR Fib head EOB NR Ankle Ankle Ankle Fib head EOB NR Ankle Ankle Ankle Ankle Fop tossa ArtH 601 15	Wrist APB 2.50 3.9 3.65 Wrist APB Elbow APB 5.47 3.0 4.48 Elbow 4.07 57 LUInar - ADM NR Wrist ADM NR Elbow ADM NR B Elbow ADM NR Wrist ADM NR NR B Elbow ADM NR Wrist ADM NR NR B Elbow ADM NR Wrist ADM NR NR B Elbow ADM B Elbow Wrist ADM NR NR B Elbow ADM B Elbow Wrist ADM NR NR B Elbow MR Ankie ADM B Elbow NR Ankie NR Portosal EDB NR Ankie NR Ankie NR Portosal AN 400 1.6 2.40 Ankie AN Ankie Ankie Ankie Ankie	R Median - A		0.41	0.7	3.39	Elbow - whist	150	44	
L Uinar - ADM - Wrist ADM NR Wrist - ADM NR B Elbow ADM B Elbow-Wrist NR Wrist ADM NR B Elbow-Wrist NR Wrist ADM NR B Elbow-Wrist NR Wrist ADM B Elbow-Wrist NR L Percental - EDB NR Ankle NR Ankle EDB NR Fab head - Ankle NR R Peoronal - EDB NR Fab head - Ankle NR R Fib head EDB NR Fab head - Ankle Fib head EDB NR Fab head - Ankle EDB Ankle AH 4 05 1 15 3 36 Peop fassa - Ankle Z50 50 50 Pop fossa AH 9 1 10 0 7 3 49 Peop fassa - Ankle Z30 50 50	L Ular - ADM Wrist - ADM B Elbow - ADM B Elbow - Wrist - ADM NR R Ular - ADM Wrist - ADM Wrist - ADM NR R Ular - ADM Wrist - ADM NR B Elbow - Wrist - ADM NR R Ular - ADM R Tronal - EOB NR Frib head - EOB NR Frib head - EOB NR Frib head - EOB NR Frib head - Att EOB NR Frib head - Att EOB NR Frib head - Att EOB NR Frib head - Att EOB NR Frib head - Att Attac - EOB NR Frib head - Att Attac - Att NR NR Frib head - Att Attac - Atta NR NR Frib head - Att Attac - Atta NR NR Frib head - Att Attac - Attac NR NR Frib head - Attac NR NR Frib head - Attac NR NR Frib head - Attac NR NR NR Frib head - Attac NR NR NR NR Frib head - Attac NR NR NR NR NR NR NR NR NR NR	Wrist	APB	2.50			Wrist - APB			
Wrist ADM NR Wrist - ADM NR BEBow ADM BEBow Wrist - ADM NR RUInar - ADM BEBow Wrist - ADM NR BEBow ADM BEBow NR BEBow ADM BEBow NR BEBow ADM BEBow NR Percenal = E08 NR Fahate NR Ankle E08 NR Fahate NR Fib head E08 NR Fahate E08 NR Fib head E08 NR Fahate E08 NR Child AH 4.00 1.0 2.40 Ankle E08 NR Ankle E08 NR Fahate E08 NR Fahate E09 R Fahate E09 Fahate E09 </td <td>Wrist ADM NR Wrist ADM NR B Elbow ADM B Elbow NR NR NR B Ular ADM B Elbow Wrist ADM NR B Ular ADM B Elbow Wrist ADM NR B Elbow ADM B Elbow Wrist ADM NR B Elbow ADM B Elbow Wrist ADM NR Fib head EOB NR Ankie EOB NR Fib head EOB NR Fahle EOB NR Fib head EOB 10 2.40 Ankie Antie EOB R Totali - AH AH<td></td><td></td><td>5.47</td><td>3.0</td><td>4.48</td><td>Elbow - Wrist</td><td>170</td><td></td><td></td></td>	Wrist ADM NR Wrist ADM NR B Elbow ADM B Elbow NR NR NR B Ular ADM B Elbow Wrist ADM NR B Ular ADM B Elbow Wrist ADM NR B Elbow ADM B Elbow Wrist ADM NR B Elbow ADM B Elbow Wrist ADM NR Fib head EOB NR Ankie EOB NR Fib head EOB NR Fahle EOB NR Fib head EOB 10 2.40 Ankie Antie EOB R Totali - AH AH <td></td> <td></td> <td>5.47</td> <td>3.0</td> <td>4.48</td> <td>Elbow - Wrist</td> <td>170</td> <td></td> <td></td>			5.47	3.0	4.48	Elbow - Wrist	170		
B Elbow ADM B B B Mint	B. Elbow ADM B. Elbow-Wrist Wrist ADM NR Wrist - ADM NR Wrist ADM NR Wrist - ADM NR B. Elbow ADM NR Wrist - ADM NR B. Elbow ADM B. Elbow Wrist - ADM NR B. Elbow ADM B. Elbow Wrist - ADM NR Portonal - EOB NR Antile EDB NR Fib head EDB NR Antile NR Fib head EDB NR Antile NR Fib head Antile 50 September NR Fib head Antile 50 September Antile Antile Antile AH 40 10 240 Antile Antile Antile Antile Antile AH 40 10 7 340 Pog fossa Antile Antile Antile Antile Antile Antile Antile Antile <td></td> <td></td> <td></td> <td>NR</td> <td></td> <td>Wrist - ADM</td> <td></td> <td></td> <td></td>				NR		Wrist - ADM			
Wrist ADM NR Wrist - ADM NR B_EBow ADM B BEbow NR NR L Percenal = EDB Ankle EDB NR Ankle EDB NR Fib head EDB Fib head Ankle EDB NR Ankle EDB NR Ankle EDB NR Ankle EDB NR Ankle EDB NR Ankle EDB NR Fa head - Ankle NR Fib head EDB NR Fa head - Ankle EDB NR Child AH 4.001 1.6 2.40 Ankle - EDB NR Child AH 4.011 1.6 2.40 Ankle - Ankle EDB Pop fossa AH 6.011 3.2.76 Ankle - Ankle EDB Fa Pop fossa AH 9.11 0.7 3.49 Pop fossa - Ankle 230 50 Fister Fis Fa Fa </td <td>Write ADM NR Write ADM NR BEBOW ADM BEBOW NR NR NR L Porceal - EOB NR Arkle - EDB NR Arkle - EDB NR Fib head EOB NR Arkle - EDB NR Arkle - EDB NR Arkle EOB NR Arkle - EDB NR Arkle - EDB NR Arkle EDB NR Arkle - EDB NR Arkle - EDB NR Arkle EDB NR Fib head - Arkle - EDB NR Rise Arkle - EDB NR C Tible -AH Arkle - BD 16 3.65 (bog foss - Arkle - 2D) 50 50 R Tible I - AH Arkle - AH -Arkle - AH </td> <td></td> <td></td> <td></td> <td></td> <td></td> <td>B.Elbow - Wrist</td> <td>1.1</td> <td></td> <td></td>	Write ADM NR Write ADM NR BEBOW ADM BEBOW NR NR NR L Porceal - EOB NR Arkle - EDB NR Arkle - EDB NR Fib head EOB NR Arkle - EDB NR Arkle - EDB NR Arkle EOB NR Arkle - EDB NR Arkle - EDB NR Arkle EDB NR Arkle - EDB NR Arkle - EDB NR Arkle EDB NR Fib head - Arkle - EDB NR Rise Arkle - EDB NR C Tible -AH Arkle - BD 16 3.65 (bog foss - Arkle - 2D) 50 50 R Tible I - AH Arkle - AH -Arkle - AH						B.Elbow - Wrist	1.1		
BEBOW ADM Image: Constraint of the second s	BEBOW ADMA ADMA <t< td=""><td></td><td></td><td></td><td></td><td></td><td></td><td></td><td>NID</td><td></td></t<>								NID	
LP proceed = EDB NR Ankle - EDB NR Ankle EDB NR Ankle - EDB NR Fib head EDB NR Ankle - EDB NR Ankle EDB NR Fa head - Ankle - EDB NR Ankle EDB If Fa head - Ankle - EDB NR Ankle EDB If Fa head - Ankle - EDB NR Ankle Ankle - ANL Ankle - ANL Ankle - ANL Optiosa AH 4.00 1.6 2.40 Ankle - ANL Pop tossa AH 9.11 0.7 3.49 Pop tossa - Ankle 230 50	L Percentel - EOB Ankle - EOB Fib head - EOB NR - Ankle				NR		B Elbow - Wrist		INIK	
Ankle EDB NR Ankle - EDB NR Fib head EDB Fib head Fib head NR Ankle EDB Fib head NR Ankle - EDB NR Fib head EDB Fib head NR Ankle - EDB NR Fib head EDB Fib head Ankle - EDB NR Fib head EDB Fib head Fib head NR Fib head EDB Fib head Fib head Fib head Thigi - AH Ankle 0 16 (2 - 240 Ankle - AH Ankle - EDB Fib head Ankle AH (4 50 113) 2.76 Ankle - AH Ankle - AH Pop fossa AH (4 50 113) 2.76 Ankle - Z30 50 Pop fossa AH (4 51 13) 2.76 Ankle - Z30 50 Pop fossa AH (4 50 11) 0.7 3.49 Pop fossa - Ankle Z30 50 Fib head	Ankle EDB NR Ankle EDB NR Fib head EDB Fab head Fab head Ankle EDB NR Ankle EDB If Fab head Ankle EDB NR Ankle EDB If Fab head Ankle EDB NR Fib head EDB If Fab head Ankle EDB NR Fib head EDB If Fab head Ankle EDB NR Fib head EDB If Fab head Ankle Ankle HA Ankle Ankle Ankle Ankle Ankle Ankle Ankle Ankle Ankle Bad Bad Ankle	L Peroneal -								
IP Propusal = EQB NR Ankle - EDB NR Ankle EDB NR Fab head NR Fib head EDB NR Fab head NR Trib head EDB NR Fab head NR Ankle EDB NR Fab head NR Ankle EDB NR Fab head NR Ankle Ankle Ankle Ankle Ankle Pop fossa Ankl 911 0.7 3.49 Pop fossa Ankle New New New New New New New New New New New New New New New New New New <td< td=""><td>IP Proposal = EOB INR Anklo - EOB NR Anklo EOB NR Fib head NR Fib head EOB NR Fib head NR Fib head EOB NR Fib head NR Fib head EOB NR Fib head NR Child ANK 0 1 6 240 Ankle AN Ankle AN 400 1.6 2.40 Ankle AN 6 60 6</td><td>Ankle</td><td>EDB</td><td></td><td>NR</td><td></td><td>Ankle - EDB</td><td></td><td>NR</td><td></td></td<>	IP Proposal = EOB INR Anklo - EOB NR Anklo EOB NR Fib head NR Fib head EOB NR Fib head NR Fib head EOB NR Fib head NR Fib head EOB NR Fib head NR Child ANK 0 1 6 240 Ankle AN Ankle AN 400 1.6 2.40 Ankle AN 6 60 6	Ankle	EDB		NR		Ankle - EDB		NR	
Ankle EDB N/R Ankle EDB Interpretation Fib head EDB Fib head Fib head Fib head Fib Ankle Ankle Fib head Fib head Fib Fib Fib Ankle Ankle Ankle Ankle Ankle Ankle Ankle Ankle Ankl	Ankle EDB NR Ankle EDB INF Fib head EDB Fib head Fib head INF INF Ankle EDB Fib head Fib head INF INF Ankle AH 4.09 1.0 2.40 Ankle ANK Ankle AH 4.09 1.0 2.40 Ankle ANK INF Pop fossa AH 0.91 1.0 3.65 Pop fossa ANK 2.50 59 R Tiblai AH 4.03 1.3 2.76 Ankle AH INF Ankle AH 4.01 0.7 3.49 Pop fossa Ankle 230 50 Pop fossa AH 9.11 0.7 3.49 Pop fossa Ankle INF INF Max Interv	Fib head					Fib head - Ankle			
Fib head EDB Fib head Antice L Tiblis AH 4.00 1.0 2.40 Arxie AH Pop fossa AHI 0.91 1.5 3.65 Pop fossa AHI R10bit AH 0.91 1.5 3.65 Pop fossa AHI 0.91 5.05 Pop fossa AHI 0.91 0.7 3.49 Pop fossa Arxie 50 Pop fossa AHI 0.11 0.7 3.49 Pop fossa Arxie 50 Pop fossa AHI 0.11 0.7 3.49 Pop fossa Arxie 50 Pop fossa AHI 0.11 0.7 3.49 Pop fossa Arxie 200 50	Fib Read EOB Fib Read Antio Thill - AH - <td< td=""><td>R Peroneal -</td><td>FDB</td><td></td><td>NR</td><td></td><td>Ankle - EDB</td><td></td><td>NR</td><td></td></td<>	R Peroneal -	FDB		NR		Ankle - EDB		NR	
L TUbel 1 - AH A (10) 1 (0) 2 (40) Anside - AN1 Anside - AN1 Pop lossa AH (10) 1 (0) 3 (6) Pog lossa Anside - AN1 Anside - AN1 Anside AH (10) 1 (0) 3 (6) Pog lossa Anside - AN1 Anside - AN1 Anside AH (10) 1 (0) 3 (2) Anside - An1 Anside - An1 Anside - An1 Anside AH (10) 0 (1)	L TIBLE ANT Ankle ANT 4 0.01 1.0 2.40 Ankle ANT Pop lossa ANT 0.01 1.5 3.60 Pop loss Ankle 250 50 Pop lossa ANT 4 0.01 1.0 7 3.40 Pop loss Ankle 230 50 Pop loss ANT 4 0.01 0.7 3.40 Pop loss Ankle 230 50 Lawrence Col 1.0 7 7 3.40 Pop loss Ankle 230 50 Lawrence Col 1.0 7 7 3.40 Pop loss Ankle 230 50 Lawrence Col 1.0 7 7 3.40 Pop loss Ankle 230 50 Lawrence Col 1.0 7 7 7 7 7 7 7 7 7 7 7 7 7 7 7 7 7 7 7	Fib head					Fib head - Ankle			
Antice Pop fossa Arit 0 ut 1 5 3 05 Pop fossa Arite 250 59 R Tibal - AH Antice Pop fossa Arit 4 53 1 3 2 76 Arite Arite 50 R Tibal - AH Antice Pop fossa Arit 4 53 1 3 2 76 Arite Arit 50 Pop fossa Arit 9 11 0 7 3 49 Pop fossa Arite 230 50 MW film im	Antice Anti-bit Bit Bit <th< td=""><td>L Tibial - AH</td><td></td><td></td><td>1.01</td><td>2.00</td><td>Ankle , AH</td><td></td><td></td><td></td></th<>	L Tibial - AH			1.01	2.00	Ankle , AH			
No. No. <td>Notice Name <</td> <td></td> <td></td> <td></td> <td></td> <td>3.65</td> <td>Pop fossa - Ankle</td> <td>250</td> <td>59</td> <td></td>	Notice Name <					3.65	Pop fossa - Ankle	250	59	
Ankle Art 4 4 53 1 3 2 70 D (0 0 0 0 0 0 0 0 0 0 0 0 0 0 0 0 0 0 0	Antio Art 4 433 1 31 2 / 0 Pop forses Arts 9 11 0 7 3 40 Pop forses Arts 9 11 0 7 3 40 Pop forses Arts 9 11 0 7 3 40 Pop forses Arts 9 11 0 7 3 40 Pop forses Arts 9 11 0 7 3 40 Pop forses Arts 2 30 50 1 1 0 11 0 7 3 40 Pop forses Arts 2 30 50 1 1 0 11 0 7 3 40 Pop forses Arts 2 30 50 1 1 1 0 11 0 7 3 40 Pop forses Arts 10 <td>Pop fossa</td> <td>An</td> <td>0.011</td> <td>1.91</td> <td>- Actual Writers</td> <td></td> <td></td> <td></td> <td></td>	Pop fossa	An	0.011	1.91	- Actual Writers				
Pop fossa AH 9 11 0.7 3 49 (1*00) function from (100) 0.01	Pop fossa AH 9 11 0.7 3 49 (1*00) fossa 201 201 201 1 more 10% 1 more					2.76	Ankle - AH	230	50	
Lipscret (DB) Lipscret (DB) Lipscret (DB) Elsente MV Max <	1/20070 1/200 <		AH	9.11	0.7	3.49	Pop fossa - Ankie	230	00	
(Unar-ADM R Maden -APD Smith Alima Smith	L UNICE 1/07 L UNICE 1/07 Sev Sev Sev Sev Sev Sev Sev Sev									
		and the second s	pres EC4	And Si Sel Si Sel Si	13.1	<u>, Tana An</u>	Aven 1 +(204	X Paracet - ED	Joine 1 92 Januar	133 5 114 +
	8.50m 2	and the second s	1470	Aran Y St Selo The Name 2 11 Anna Standard 2	13-13-	t Taxa Am	400 - 4(30) 4(30) 4(30) 4000 4000 300 300 300 300 300 3	X Pauses - 50 R Madan - 458	Autors 1 S2 3mA S2 3mA S2 3mA S2 3mA S2 3mA	R User-ADM
	8.50m 2	and the second s	1470	Aran Y St Selo The Name 2 11 Anna Standard 2	13-13-	, 1000 AT	400 - 4(30) 4(30) 4(30) 4000 4000 300 300 300 300 300 3	R Parenter 10	Autors 1 S2 3mA S2 3mA S2 3mA S2 3mA S2 3mA	R User-ADM
		and the second s	1470	Aran Y St Selo The Name 2 11 Anna Standard 2	13-13-	(1000 30 1	400 - 4(30) 4(30) 4(30) 4000 4000 300 300 300 300 300 3	R Pyronge 10	Alan 1 32 Jan 32 Jan 33 Jan 34	R User-ADM
		and the second s	1470	Aran Y St Selo The Name 2 11 Anna Standard 2	13-13-	, 1000 AN	2000	R Sponse IC	June 1 12 June 22 June 23 June 23 June 24 June 24 June 24 June 25 June 26 June 26 June 26 June 27 June	R User-ADM
10000		and the second s	1,270	Acces of Section 1 Section 2 Section	13-13-	1 Tana An 1	2000	R Machen - APT	June 1 12 June 22 June 23 June 23 June 24 June 24 June 24 June 25 June 26 June 26 June 26 June 27 June	R. Law - A2M

Picture 3: NCV report of the patient

Furthermore, Tables 2 and 3 show the initial and discharge assessment of the case for various outcome measures and muscle strength in detail. A Nerve Conduction Velocity (NCV) test was also conducted, as seen in Picture 3, which showed severe motor axonal neuropathy in all tested nerves of the bilateral upper and lower limbs. The ICF model for Disability was considered for designing the child's rehabilitation intervention (Figure 1). The model shows physical difficulties and the child's aim of participation. Also, the family is supportive, and the house is located on the ground floor, which are supportive elements for rehabilitation.

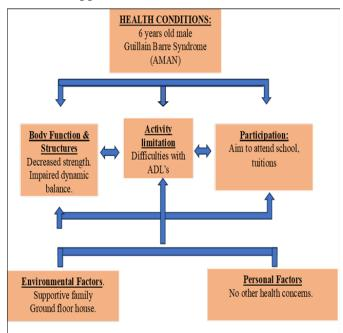

Figure 1: ICF model with factors specific to the case

Test and Measures	Initial (November 2 nd , 2021)	Discharge (October 31 st , 2022)
Active Range of motion (AROM)	All AROMs were complete (except dorsiflexion 5° B/L	All AROMs were com- plete (including ROM of dorsiflexion 15° B/L)
Posture	The forward head is scapular protected, the right shoulder is elevated, and there is increased lumbar lordosis.	No deviation seen
Locomotion/gait	Contact guarding of 1 person i s required. Not able to maintain sitting balance. No inde- pendent	Ambulates independently and can run. There is a slight difference in the spatial gait parameter between
	gait.	the left and right foot.
Manual muscle testing (MMT)	Increased weakness of distal extremities > proximal extrem- ities.	Predominantly weakness in B/L G. Medius
Gross motor coordination	Impaired heel-to- shin and rapid alternating move- ments.	Intact with accuracy, preci- sion, and speed.
Single leg stance	Unable to perform	30-second bilaterally

Overall neurop- athy limitation scale (ONLS)	12/12 (maximum disability)	0/12 (No disability)
Hughes Severity Scale	Hughes score 4 (Bedridden or chair bound)	Hughes score 1 (slight clinical symptoms and signs)
Pediatric Berg Balance Scale	16/56 (Wheel- chair-bound)	47/56 (Independent)
Modified Func- tional Indepen- dence Measure (FIM)	52/126 (Level 2- Maximum assis- tance)	124/126 (Level 7 – Complete independence)
Dynamic Gait Index (DGI) with modification for children	0/24 (Severe fall risk)	22/24 (safe ambulator)
Borg Rate of per-	At rest: 9/20	At rest: 6/20
ceived exertion (RPE)	On activity: 19/20	On activity: 14/20

 Table 2: Initial and Discharge assessment including various tests and outcome measures

Manual Muscle		Initial	On Discharge		
Testing (MMT)	Left	Right	Left	Right	
Shoulder flexor	4	4	5	5	
Shoulder extensor	3	3	5	5	
Shoulder abductor	3	3	5	5	
Shoulder IR	3	3	4	4	
Shoulder ER	3	3	4	4	
Elbow flexor	4	4	5	5	
Elbow extensor	4	4	5	5	
Forearm supinator	3	3	5	5	
Wrist flexor	3	3	5	5	
Wrist extensor	3	3	5	5	
Hip flexor	3	3	5	5	
Hip extensor	4	3	5	5	
Hip abductor	4	3	3	3	
Hip adductor	3	3	4	4	
Hip IR	3	3	4	4	
Hip ER	3	3	4	4	
Knee flexor	4	4	5	5	
Knee extensor	4	4	5	5	
Ankle dorsiflexor	3	3	5	5	
Ankle planter flexor	3	3	5	5	
Trunk Flexor		2		4	
Trunk Extensor		2		4	

Table 3: MMT (Manual Muscle Testing) of majormuscle groups

INTERVENTION

The intervention was designed to keep the short-term and long-term rehabilitation goals in mind. The goals are as follows. A progressive Program using Functional exercises was used. It is further divided into four subcategories.

- I. Functional Training
- II. Cardio-Respiratory Training
- III. Balance Training
- IV. Coordination Training

Exercises progressed from Passive ROM through gravity eliminated AROM and antigravity, AROM to resisted functional exercises. Exercises were performed for the upper extremities, lower extremities, and trunk with 5-10 repetitions. The exercises were stopped before the patient reported fatigue. The session typically lasted 60 minutes. The detailed rehabilitation Program is shown in Table 5.

Intervention Goals							
Short-term goals to be achieved in 4-6 weeks.	Long-term goals to be achieved in 8- 12 weeks.						
 Restoration of maximal independence. To improve strength and range of affected joints. Maintenance of airways. Patient and family counselling and motivation to decrease fear of fall and boost up level of confidence. 	 Good alignment of posture. To maintain static balance and improve dynamic balance. Maintain proper gait pattern with coordinated movements. Maintain the strength of mus- cles and range of motion. Maintenance of airways. Lifestyle modifications. Regular follow-ups and reas- sessment. 						

Table 4. Goals for Rehabilitation Protocol

TYPE/ EXERCISE	FREQUENCY	INTENSITY	DURATION/ TIME	DESCRIPTION				
FUNCTIONAL TRAINING								
Hurdle crossing	4 Rounds of 6 hurdles / per session 6 days a week	½ kg weight cuffs, six hurdles	Within half an hour for FT	Forward and Sideways crossing of hurdles with a height of 1 foot				
Stair climbing	1 set/ session 5 times a day	½ kg weight cuffs ~100 (50+50) stairs		For promoting hip and knee flexion				
Bird Dog Exercise	2 sets/ session 5 days a week	½ kg weight cuff 12 reps with 5 sec hold time	5 minutes	For the core strengthening				
Pushups against the wall	2 sets/ session 5 times a week	12 reps		For strengthening of shoulder, chest, and back musculature				
Ball toss with therapist	2 sets/ session 5 times a week	12 reps						
Jumping jacks	2 sets/session 5 times a week	12 reps						
Step up and step down on stairs	2 sets/ session 5 times a week	12 reps						
Stepping over 19" foam pad	3 sets/ session 5 times a week	20 reps.						
Marching on plane	2 sets/ session 5 times a week		2 minutes for each set					
Jumping the hurdle of 4"	2 sets/ session 5 times a week	20 reps						
Hanging on ladder	3 sets/ session 5 times a week		For 1 minute for each set					
Squats	3 sets/session 5 times a week	20 reps						
Walking on a ladder	3 sets/ session 5 times a week			Quick step forward, backward and sideways				
Kicking the ball	3 sets/ session 5 times a week	20 reps						

CARDIO-RESPIRATOR	Y TRAINING			
		1	Γ	
Bicycle ergometry	5 times/ week	45% HRmax	15 minutes	
Incentive spirometry	10 inhalations/session Thrice a week	Breaths should be held for at least 2 or 3 seconds at a minimum at full inspiration. Expiration is performed slowly and calmly with the lips.		
Manual chest wall compression	1 cycle/ session Thrice a week		5 minutes	Done by pressing the bilateral lower rib cage during expiration.
BALANCE TRAINING				
One leg standing.	2 sets/ session 5 times a day	15 reps.	30 sec holds with eye open; 5 sec with eye closed	To improve stability and reduce falling risk
Toe and heel raise.	2 sets/ session 5 times a day	15 reps		
Marching on plane	2 sets/ session 5 times a day	15 reps		
Walking on a ladder	3 sets/ session 5 times a week			Quick step forward, backward and sideways
Mild perturbations (backward, forward, sideways) in standing position	2 sets/ session 5 times a day	15 reps		
COORDINATION TRAI	NING			
Drawing a circle	2 sets/ session 5 times a day	15 reps		
Touch therapist's finger with toe.	2 sets/ session 5 times a day	15 reps		
Heel on shin.	2 sets/ session 5 times a day	15 reps		
Alternate heel to knee and heel to toe	2 sets/ session 5 times a day	15 reps		
Drawing a circle	2 sets/ session 5 times a day	15 reps		
	1	Lailed Protocol Followed fo	1	ļ

Table 5. Detailed Protocol Followed for Rehabilitation

FOLLOW-UP AND OUTCOME MEASURES:

The child showed improvement after 7-8 weeks of regular and supervised home exercises. The drastic improvement seen in Picture 4, where the child crosses hurdles. The progress was observed and documented regularly; the difference was seen between the various outcome measures from the initial assessment (November 2nd, 2021) to the day of discharge (October 31st, 2022).

Primary outcome: Muscle Strength using Manual Muscle Testing (MMT); Disability and Progression of the disease using the Overall Neuropathy Limitation Scale (ONLS) and Hughes Severity Scale; Cardio-respiratory fitness using Borg Rating of Perceived Exertion (Original). *Secondary outcome:* Balance using the Pediatric Berg Balance Scale (BBS); Mobility and Gait parameters using Dynamic Gait Index (DGI). Table 6 shows the difference in pre- and post-rehabilitation scores of outcome measures.



Picture 4: Phase III Rehab session

Outcome Measures	Range of Score	Pre	Post	Diff.
Hughes Severity Scale	0-6	4	1	-2
Overall Neuropathy Limita- tion Scale	0-12	12	0	-12
Pediatric BBS	0-56	16	47	31
DGI	0-24	0	22	22
RPE- Rest	6-20	9	6	-3
RPE- Activity	6-20	19	14	-5

Table 6: Pre and post-intervention values of outcomemeasures and differences among them

RESULT

The child showed improvement after 7-8 weeks of regular and supervised home exercises. The drastic improvement is shown in Picture 4, where the child can cross hurdles.

The progress was observed and documented regularly; there was a difference between the various outcome measures from the initial assessment (November 2nd, 2021) to the day of discharge (October 31st, 2022). Table 6 shows the pre and post-intervention scores and the Differences between them. The bar graphs are used to depict every outcome measure in detail.

Hughes Severity Index and Overall Neuropathy Limitation Scale

- Figure 2 shows that higher scores in Pre-Intervention for both tests indicate maximal disability.
- Hughes Severity Scale improved from moderate disability to mild disability.
- Overall neuropathy limitation scale (ONLS) depicts an initial maximal disability (Score 12) to no disability (Score 0) at discharge.

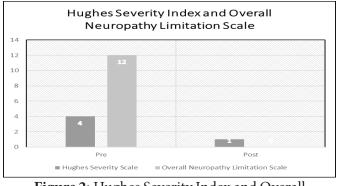

Figure 2: Hughes Severity Index and Overall Neuropathy Limitation Scale

Pediatric BBS and Dynamic Gait Index

- Figure 3 shows pre-intervention lower scores for both tests, indicating severe fall risk.
- Pediatric BBS improved from severe fall risk (16) to independent ambulator (47).
- Dynamic gait index (DGI) shows drastic improvement from severe fall risk (0) to safe ambulator (22).

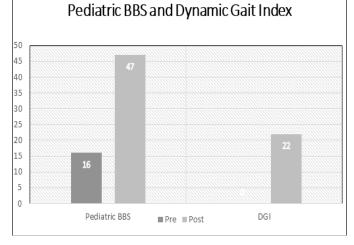

Figure 3: Pediatric BBS and Dynamic Gait Index

Borg Rate of Perceived Exertion (At Rest and Activity)

- The original version of borg was used (6-20 rating scale).
- Figure 4 shows that Borg rate of perceived exertion (RPE) showed drastic improvement at rest and activity between pre and post-rehabilitation.
- The B-RPE at rest improved from very light (9) to veryvery light (6).
- The B-RPE at activity improved from very-very hard (19) to somewhat challenging (14).

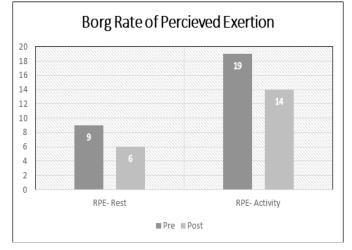

Figure 4: Borg Rate of Perceived Exertion (At Rest and Activity)

DISCUSSION

In this case report, we evaluated and rehabilitated a 6-year-old boy with the AMAN subtype of GBS. It was possible with the combined efforts of the patient, caretakers, and physiotherapists, which helped to develop the care and treatment plan. Although there were few clinical studies on managing GBS with physiotherapy,

Int J Physiother 2025; 12(1)

the available evidence suggested that an exercisebased treatment plan that targeted the symptoms was necessary.

The Rehabilitation strategies were tailored to the patient's symptoms. Some symptoms were required to improve before other problems could be addressed. For example, respiratory control, weak muscles, and the trunk must be focused on before reeducating people to stand and walk. As a result, a structured treatment plan and procedure were developed for the patient.

Gradually, all the systems were targeted and showed improvement with continued exercise intervention. The symptoms were reduced gradually. A significant improvement was seen in the trunk muscle group, and the patient progressed to standing. At the time of discharge, he was able to run, jump, and play like other kids in school.

Evidence-based research, including longitudinal and randomised controlled trial studies, has yet to be conducted to make physiotherapy intervention effective.

The Physiotherapy treatment was effective because he enjoys spending time with his pals and has played football and other extracurricular activities. The protocol was designed to keep his interest in mind as a goal.

There is a dearth of case studies about the rehabilitation of GBS following such severe respiratory dependency. Our study structured various exercise types, tailored to patient needs, and intervened with supervision to the pediatric case.

The physical therapy sessions were carefully planned to focus on specific functional activities, considering the patient's presenting symptoms at each session. By adopting this approach, the physical therapy interventions successfully helped the patient achieve their goal of safe ambulation. Physical therapists must remain vigilant in assessing the patient's immediate and ongoing responses to treatment to ensure that the exercises prescribed are appropriate in type and intensity. The exercises should be challenging enough to elicit a physiological and therapeutic response but remain within the patient's irritability threshold to prevent undue fatigue and nervous stress [5].

Seven studies were included in a systematic review of the influence of exercise on adult patients with GBS. In most studies, aerobic training was performed, and cycling was found to improve the functional status of GBS patients. A study also gave progressive functional exercise intervention and found significant improvement in mobility and MMT. In the same review, supervised and structured exercises showed improvement in fatigue, isokinetic strength post 12 weeks, improvement in Physical domains of SF-36, and increased VO2 by 20% [6].

Although large-scale studies on this topic are limited, this case study demonstrates that physical therapy interventions can effectively aid Guillain-Barré Syndrome (GBS)

patients in restoring function and reducing disability. The significance of this case lies in the rare opportunity to document the outcomes of physiotherapy interventions for GBS in a pediatric case. At discharge, the patient had achieved all goals and returned to their prior functional status, with only mild postural deviation and minimal weakness. This case shows the effectiveness of function-based interventions in managing Guillain-Barré syndrome (GBS) in childhood. Future research could explore and compare the outcomes of different physiotherapy approaches for GBS in pediatric populations.

CONCLUSION

Hence, structured and supervised exercises, including supervised cycling or prescribed unsupervised exercises and aerobic activities have shown significant improvement in strength, balance, gait, and cardiorespiratory functions.

This case report has been structured in accordance with the CARE (Case Report) guidelines to ensure the clarity, transparency, and completeness in reporting.

REFERENCES

- Yildirim S., Adviye R., Gül H. L.& Türk Ü. Acute Motor Axonal Ne uropathy (Aman) With Motor Conduction Blocks in Childhood; Case Report. Iranian journal of child neurology. 2016; 10(1): 65– 69.
- [2] Kalita J., Misra U. K., Goyal G. & Das, M. Guillain-Barré syndrome: subtypes, pes, and predictors of outcome from India. Journal of the peripheral nervous system. 2014; 19(1): 36–43. https://doi. org/10.1111/jns5.12050.
- [3] Meena, A. K., Khadilkar, S. V., & Murthy, J. M. Treatment guidelines for Guillain-Barré Syndrome. Annals of Indian Academy of Neurology. 2011; 14(Suppl 1): S73–S8 https://doi.org/10.4103/0972-2327.83087.
- [4] Patel D., Arjun S., Sanivarapu R., Akella J., Iqbal J. & Alaverdian, A. Severe respiratory compromise in acute motor axonal neuropathy, a rare variant of Guillai n-Barré syndrome. Chest. 2019; 156(4): A1226–A1227. doi:10.1016/j.chest.2019.08.1109.
- [5] GBS/CIDP Foundation International. Guidelines for physical and occupational therapy. Retrieved on September 20, 2014 at www.gbs-cidp.org/wpcontent/uploads/2012/0 1/PTOTGuidelines.pdf.
- [6] Simatos Arsenault N., Vincent Yu, B. H., Bastien R. & Sweeney A. Influence of Exercise on Patients with Guillain-Barré Syndrome: A Systematic Review. Physiotherapy Canada. Physiotherapy Canada. 2016; 68(4):367–376. https://doi.org/10.31 38/ ptc.2015-58.